

Case Report

Transcatheter Closure of Traumatic Ventricular Septal Defects: Two Cases and a Review of the Literature

Tai H Pham, Matthew S Glassy, Gagan D Singh, Jason H Rogers*

1University of California, Division of Cardiovascular Medicine, California, USA

***Corresponding author:** Jason H Rogers, MD Division of Cardiovascular Medicine, University of California, Davis Medical Center, Sacramento, California 95817, USA, , Email: jhrogers@ucdavis.edu; Telephone: (916) 734-3764

Received: 04 January 2022; **Accepted:** 11 January 2022; **Published:** 14 February 2022

Citation: Tai H Pham, Matthew S Glassy, Gagan D Singh, Jason H Rogers. Transcatheter Closure of Traumatic Ventricular Septal Defects: Two Cases and a Review of the Literature. *Cardiology and Cardiovascular Medicine* 6 (2022): 42-50.

Keywords: Traumatic ventricular septal defects; cardiac

1. Introduction

Traumatic ventricular septal defects (VSDs) complicate 1-5% of penetrating cardiac injuries and can occur from direct lacerations (i.e. stab or gunshot) or contusions [1, 2]. Although any cardiac structure can be involved, most cases of traumatic cardiac injuries involve the ventricular chambers with more than 50% occurring on the right ventricular (RV) free wall given its anterior location [3, 4]. Only 10-25% of patients with a penetrating cardiac injury survive to reach hospital care and only 20% have stable hemodynamics on arrival [4, 5]. At presentation, stabilization of penetrating cardiac injuries is the priority

and sternotomy or thoracotomy with exploration should be considered when there is hemodynamic instability [6]. Immediate treatment involves repair of free wall lacerations and a thorough cardiac examination is often deferred if the causative lesion is identified and repaired [7]. VSDs can be diagnosed immediately or weeks after the initial injury and may not be noted on initial surgical exploration [8]. Management of these traumatic VSDs are challenging since patients can have numerous other injuries. Although some small VSDs may close spontaneously, they can enlarge over time as a result of remodeling and turbulent flow. This can result in significant left to right shunting with signs and symptoms of congestive heart failure that are often preceded by enlarging cardiac chambers and elevation in right ventricular systolic pressure (RVSP) [9,

10]. Although open surgical repair with sternotomy can be performed, transcatheter repair is less invasive and can be effective. Technical challenges include the heterogeneous nature of these defects in terms of size, location, irregularity, and potential proximity to surrounding structures. We herein present two illustrative cases and review of the literature.

2. Case Reports

2.1 Case 1

A 25 year-old man suffered an anterior stab wound during a physical altercation. Emergent surgical exploration revealed no evidence of penetrating cardiac injury at that time. After discharge he was found to have a mid-muscular VSD on transthoracic echocardiogram (TTE). He was asymptomatic and was followed for many years with clinical monitoring of symptoms and serial TTEs. Cardiac catheterization 19 years after the initial injury revealed a left to right shunt with a pulmonary to systemic flow ratio (Qp:Qs) of 1.7. On TTE, RV and left ventricular (LV) chamber sizes were normal, left ventricular ejection fraction (LVEF) was normal, and the RVSP was estimated at 32 mm Hg. At 52 years-old (27 years after his initial injury), he began to develop symptoms of decreased exercise capacity as well as worsening dyspnea on exertion (DOE) with NYHA class II symptoms. Subsequent TTE revealed increasing LV and RV diameters. He was again referred for cardiac catheterization which revealed a Qp:Qs of 2.4, prompting a plan for transcatheter VSD closure. A TEE demonstrated a 0.7 x 0.7 cm muscular inferoseptal VSD (Figure 1a).

An Amplatzer muscular VSD occluder (VSD-MUSC) was planned for closure. The technique of transcatheter closure is similar to the common technique for closure of congenital VSDs. The defect is crossed from the LV with a wire which is snared in the pulmonary artery and externalized through the

femoral vein creating an AV loop wire. Over this, a delivery sheath is advanced over the wire from the RV into the LV and the occluder device is deployed in the usual fashion with deployment of the proximal disc, waist, and distal disc in sequence. A safety “buddy” wire may be left in place to allow ease in recrossing the defect in situations where the occluder device must be recaptured or prolapses due to unstable seating. In this case, there were multiple failed attempts to deploy 12, 18, 20 and 22-mm VSD occluder devices due to inability to span the muscular septum and obtain optimal positioning under transthoracic echocardiogram (TEE) and fluoroscopic guidance. An 18-mm Amplatzer septal occluder device (ASO) was then deployed with stable position and minimal residual shunt (Figure 1b). The technique used was to deploy the distal disc in the LV, and have the proximal disc constrained within the defect (Figure 1b). On post-operative day one, TTE showed a left ventricular internal diameter in diastole (LVIDd) of 6.2 cm (4.1 - 5.8 cm) and mid right ventricular dimension (RVd) of 3.8 cm (2.7 - 3.3 cm). There was no evidence of hemolysis and he was discharged with aspirin and clopidogrel. One month later on follow up, he reported resolution of his symptoms and noted improved exercise tolerance. A follow up TTE revealed a minimal residual shunt with a decrease in LVIDd to 5.6 cm, a decrease in RVd to 3.0 cm, and an estimated RVSP of 27 mm Hg (Figure 1c).

2.2 Case 2

A 32-year-old inmate at a local prison presented after a stab wound to the left anterior chest with a left-sided pneumothorax requiring a chest tube for decompression. Due to persistent hypotension, the patient was taken to the operating room emergently. Upon opening the pericardium, clot and blood were noted with immediate improvement in blood pressure after evacuation. Further inspection revealed a single small laceration on the free wall at the apex of the

heart. The laceration was repaired, a right pericardial window was performed, and a Swan-Ganz catheter was placed for continued hemodynamic monitoring.

Post-operative TTE revealed an antero-apical 0.7 x 1.1 cm muscular VSD with a Qp:Qs of 2.0 (Figure 2a). After discussion with cardiothoracic surgery, he was considered at increased surgical risk and percutaneous transcatheter Amplatzer occlusion was planned. Subsequent pre-operative cardiac catheterization revealed a Qp:Qs of 1.5 with variability in pulmonary artery saturation measurements, suggesting either sampling variability or a dynamic nature to the VSD. Unfortunately, his hospital course was complicated by methicillin-sensitive staphylococcus aureus (MSSA) bacteremia from an antecubital abscess, requiring intravenous (IV) antibiotics. He remained hemodynamically stable during the rest of

his hospitalization and was discharged back to prison with 4 weeks of IV nafcillin and plans for transcatheter VSD closure after blood culture clearance and completion of his antibiotic course. He returned two months later and pre-procedure TTE showed an LVIDd of 5.5 cm and a mid RVd of 3.11 cm. Closure of VSD was first attempted with a 14-mm VSD-MUSC device. This was removed without deployment as secure positioning under TEE and fluoroscopy was not achieved. An 18-mm Amplatzer VSD-MUSC device was then deployed with stable position and significant reduction in left to right shunt (Figure 2b). He was discharged in stable condition with aspirin and clopidogrel. On follow up one month later the patient reported no cardiac or respiratory symptoms and his follow up TTE demonstrated an LVIDd of 4.9 cm and a mid RVd of 2.8 cm with a trivial left to right shunt (Figure 2c).

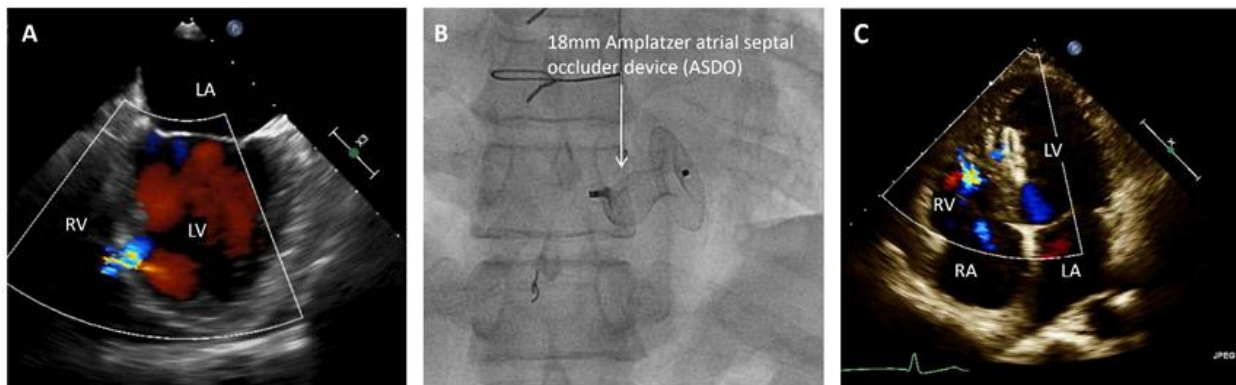

Figure 1: (A) Pre-operative transesophageal echocardiogram demonstrating left to right shunting through the VSD in the 4-chamber view. (B) Fluoroscopic still image of the successfully deployed 18mm ASDO. (C) An apical 4-chamber view from the one-month post-operative TTE which shows minimal residual shunting around the ASDO.

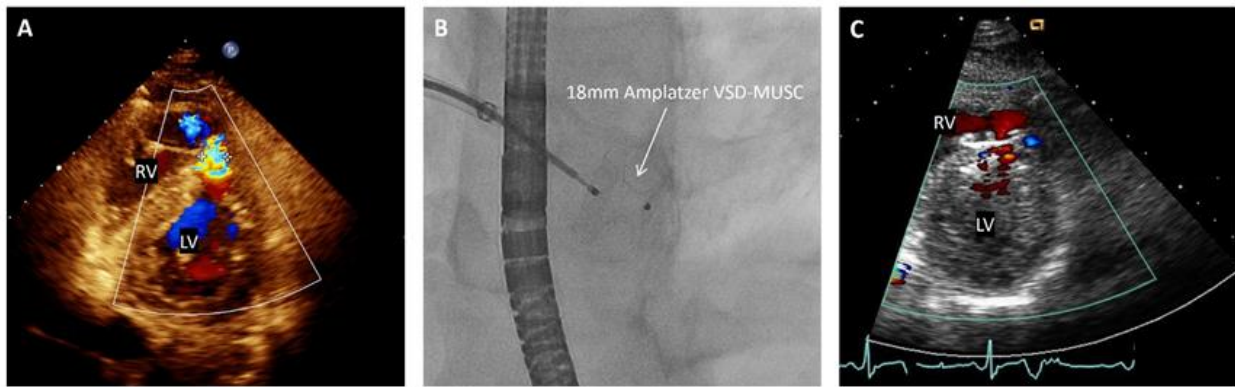

Figure 2: (A) An off-axis apical view from the pre-operative echocardiogram demonstrating a left to right shunt through the traumatic VSD. (B) Fluoroscopic still image of the successfully deployed 18mm Amplatzer VSD-MUSC device. (C) A parasternal short view from the 1-month post-operative transthoracic echocardiogram with a small residual shunt around the device.

3. Discussion

3.1 Timing

Traumatic VSDs usually arise with deep penetrating chest trauma (typically anterior or left chest) with subsequent creation of an injury tract that involves the free wall of the RV and interventricular septum (Figure 3). Despite improvements in resuscitative efforts, blunt force and penetrating chest trauma complicated by structural cardiac injuries remain a management challenge [1]. Surgical relief of obstructive causes of acute shock and direct repair of free wall injuries take priority [5, 11, 12]. Patients in extremis from intracardiac injuries should undergo acute surgical closure of traumatic VSDs [8]. In cases where VSD closure is not emergent, percutaneous transcatheter intervention with occluder devices is a worthwhile alternative to surgical patch repair [13]. Furthermore, time may allow for development of granulation tissue and fibrosis, which can result in spontaneous closure or permit the tissue to be more

amenable to stabilization with surgical sutures or a transcatheter occluder device [8, 14]. The patient's comorbidities may also influence the timing and preferred approach (surgical vs. transcatheter). As illustrated in our second case, the development of MSSA bacteremia precluded definitive closure until completion of his antibiotic course. When a delayed approach is decided, close follow up in clinic is important to assess for any new or worsening symptoms of heart failure. Serial TTEs can be done to assess for structural or hemodynamic changes. Closure should be considered if there is a significant left to right shunt with $Q_p:Q_s > 1.5$, chamber dilation, elevated pulmonary artery pressures, congestive heart failure, and/or attributable symptoms [13]. Of note, left to right shunting can be difficult to accurately measure and can be grossly underestimated with echocardiography [1, 15]. In our second case, the $Q_p:Q_s$ was influenced by dynamic VSD closure as well as hyperdynamic cardiac output from sepsis.

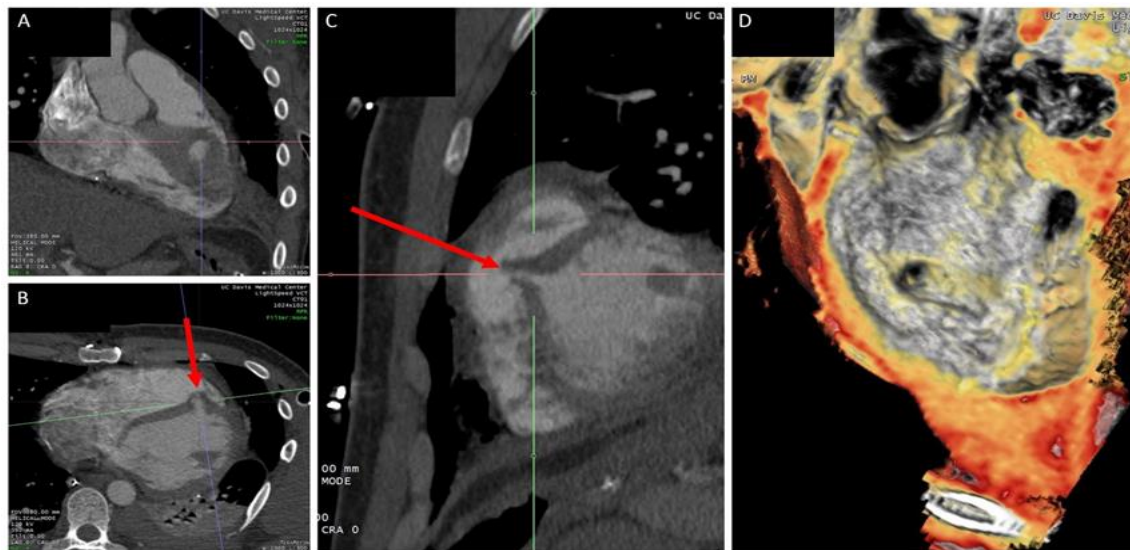

Figure 3: (A) Coronal view from the pre-procedure CT chest showing the defect along the muscular ventricular septum. (B) Axial cross-section view from the same CT study with the red arrow showing the medial to lateral trajectory of the penetrating object. (C) Sagittal view of the defect with red arrow demonstrating the superior to inferior angle of the penetrating object. (D) CT reconstruction with an en face view from the left ventricle of the VSD.

3.2 Anatomy

Anatomical considerations also influence the decision regarding the optimal approach. Surgical repair has inherent risks of operative and re-operative morbidity and mortality. The choice and type of surgical repair can have consequences of ventricular scarring, injury to underlying conduction, damage to surrounding valvular structures, and even lead to coronary vessel impingement [8, 16, 17]. Transcatheter Amplatzer VSD-MUSC devices have been widely implemented in the adult congenital population to avoid complex and recurrent surgical operations [18]. Transcatheter treatment of muscular adult congenital VSDs have seen excellent results with up to 97% successful closure rates and low rates of complications. Complex VSDs near papillary muscles or chordae, and VSDs very low in the apex or high in the perimembranous septum may not be amenable to transcatheter device closure [17]. Specifically, perimembranous VSDs lie in proximity to the tricuspid and aortic valves as well as the cardiac conduction system. Placing a percutaneous closure

device in this location is generally prohibitive but can be possible in select cases [18, 19].

3.3 Device selection

The inaccuracy of echocardiographic measurement, friability of tissue, septal location, irregular course of traumatic injuries, and the structures in proximity all play a role [8]. Some operators have reported choosing a device size according to echo-derived measurements, while others have reported success with oversizing the device by 1-2 mm larger than the VSD [13, 20]. Yet others have been successful with oversizing by at least 50%, similar to a post-MI VSD [16]. In approximately half the cases reviewed, balloon sizing was used to mitigate the inherent difficulties with sizing on echocardiogram but our review did not demonstrate any benefit in reduction of devices used compared to cases that did not utilize balloon sizing. Availability of specific devices and sizes also affected which devices were ultimately used to close the defect. Several case reports noted using an available ASDO despite operator preference

for VSDOs of the same size due to availability issues [21]. For several decades, novel use of other occluder devices has been utilized for traumatic VSD closure to address the heterogeneity of these injuries. In one case series, Amplatzer patent ductus arteriosus occluders (ADO device) were used in three patients who developed VSDs from acute chest trauma [22]. In their experience, use of the PDA occluders offered several advantages over the Amplatzer VSDO or ASDO's. The smaller singular distal disc is held in place by the higher pressures of the left heart. The PDA occluder may also decrease the risk of ventricular outflow tract obstruction as compared to the two-disc systems of the Amplatzer septal occluder devices. The main limitation of the ADO device is relatively smaller waist diameters of 5 to 12 mm and lack of a right ventricular retention disc.

Occluder devices carry their own set of complications that need to be considered, including prolapse into the left or right ventricular cavities, outflow tract obstruction, embolization, thrombus formation, erosion, conduction block from mechanical compression, and papillary muscle entrapment with impairment of valvular function. Understanding these risks and proper device selection is critical. There are commercially available muscular VSD occluder devices with waist diameter ranging 4 to 24 mm, waist length 7 mm, and both discs the same size, 5 to 8 mm larger than the waist diameter. Larger Amplatzer post-infarct muscular VSD occluders (VSD-MUSCPI) are also available in waist diameters 16 to 24 mm, with the main differences being a larger waist length of 10 mm and both discs 10 mm larger than the waist diameter. Finally, ASOs are available in very large waist sizes up to 38 mm with the main limitation being a very short waist length of 3 or 4 mm. These ASO devices can be used to close VSDs as well [13, 16, 23]. The technique involves deploying the larger distal disc flush against the LV septal wall and the proximal disc within the defect, as with

the first case we presented. As a note of caution, ASO devices are prone to hemolysis as their construction with Nitinol mesh and polyester is not designed for the higher pressures of the LV and RV, and clinical monitoring for hemolysis after implantation is recommended. Since ASOs have a waist thickness of 4 mm compared to 7 mm in VSDO devices the thicker septum may experience higher compression forces with the use of an ASO, resulting in conduction block or compromised intramyocardial circulation. Additionally, the thicker muscular interventricular septum may deform a thinner ASO device during systole and result in incomplete occlusion and continued shunting as was seen by Suh et al. [17].

In summary, the selection of a compatible and appropriately sized device can be challenging. We have reviewed prior published reports and summarized the findings in Table 1. These published cases have demonstrated the feasibility of transcatheter occluder devices for traumatic VSD closure and its safety profile in the perioperative and post-operative periods. All but three cases reviewed resulted in successful deployment of occluder devices. One case required surgical removal and patch repair secondary to bilaterally deformed discs and persistent high velocity shunting. Another case required surgical repositioning of distal disc after it was shown to have partially prolapsed into the right atrium across a disrupted tricuspid valve. Residual shunts were common, but none were noted to be hemodynamically compromising. The most common complication was hemolysis, with several cases significant enough to require blood transfusions. Questions remain regarding the long-term durability of these devices, and there have been no clinical trials evaluating the non-inferiority of percutaneous traumatic VSD closure over surgical repair.

Table 1. Summary of published cases of transcatheter closures of traumatic ventricular septal defects

Author	Year	Type of injury	Location of VSD	Qp:Qs	Associated cardiac injuries	Associated non-cardiac injuries	Surgical cardiac repair	Time to diagnosis	Time from presentation to closure	Echocardiographic sizing	Angiographic / balloon sizing	Type of access	Type of imaging during closure	Device(s) attempted	Final device used	Clinical outcome
Berry et al	2006	Penetrating stab	upper anterior muscular septum	1.7	RV free wall laceration with tamponade	Left internal mammary artery laceration	RV free wall ligation	At time of trauma	5 months (failed closure at 4 weeks)	7 x 11 mm on RV side and 7 x 13 mm on LV side	***	Arteriovenous (AV) loop via the right femoral artery (RFA) and right femoral vein (RFV)	Continuous TEE	14 mm Amplatzer VSDO (prolapsed)	18 mm Amplatzer VSDO	Well seated, no residual shunt
Dedic et al	2015	Penetrating stab	mid muscular septum	***	LV laceration	Left lung laceration	LV ligation	At time of trauma	During initial hospitalization	13 x 11 mm	16 mm	AV loop via right internal jugular vein (RIJ) and RFA	Continuous TEE	20 mm Amplatzer post-MI VSDO	20 mm Amplatzer post-MI VSDO	Minimal residual shunt
Taimur et al	2013	Penetrating stab	mid muscular septum	1.3 initially, then 4.1 at time of closure	RV and LV laceration with tamponade	Left hemothorax and left lower lobe laceration	RV and LV free wall ligation	At time of trauma	7 weeks after discharge from initial hospitalization	12 x 13 mm	14 mm	AV loop via RIJ and RFA	Continuous TEE	16 mm Amplatzer VSDO (prolapsed)	24 mm Amplatzer ASDO	Mild hemolytic anemia. Small 1.5 mm residual defect
Alidoosti et al	2013	Penetrating stab	upper anterior muscular septum	2.5	RV laceration with tamponade	Lingular laceration	RV free wall ligation	40 days	2-3 months after discharge from initial hospitalization	5 x 5 mm	13 mm	AV loop via RFA and RFV	Continuous TEE	14 mm Amplatzer VSDO (prolapsed)	24 mm Amplatzer ASDO	No residual shunt, no hemolysis
Suh et al	2009	Penetrating stab	mid anterior muscular septum	2.3	RV laceration	None	RV free wall ligation	1 day	Within 1 week	17 x 14 mm	***	AV loop via RIJ and RFA	Continuous TEE	16 mm Amplatzer VSDO (undersize)	28 mm Amplatzer ASDO	Failed device closure and hemolysis
Lee et al	2008	Penetrating stab	apical muscular septum	2.2 by oximetry	RV and LV laceration with tamponade	None	LV ligation and VSD with teflon pelt	At time of trauma	6 months after initial surgical repair	8 mm	***	AV loop with extraction from RFV	Continuous TEE	10 mm Amplatzer VSDO	10 mm Amplatzer VSDO	Minimal residual shunt
Pesenti-Rossi	2003	Penetrating stab	mid muscular septum	3.7 by oximetry	RV laceration with tamponade, tricuspid regurgitation secondary to a prolapsed septal valve from two papillary muscle ruptures	None	VSD with teflon patch, repair of two papillary muscles, RV free wall ligation	At time of trauma	1 month after surgical repair (dehiscence of patch)	***	12 mm	AV loop via unspecified vessels	Continuous TEE	12 mm Amplatzer VSDO (prolapsed)	15 mm Amplatzer VSDO	Minimal residual shunt, mild hematuria and hemolytic anemia
Ali et al	2013	Penetrating stab	mid-muscular septum	1.2 with continuity and 4.1 with Fick	RV and LV laceration with tamponade	Left lower lobe lung injury and left hemothorax	RV and LV free wall ligation	At time of trauma	4 weeks	12mm	14 mm	AV loop via RIJ and RFA	Continuous TEE	16 mm Amplatzer VSDO (prolapsed), 24mm VSDO unavailable	24 mm Amplatzer ASDO	Mild residual shunt, self-limiting hematuria and mild anemia
dos Santos et al	2017	Blunt chest trauma from motor vehicle accident (MVA)	Mid-anteroseptal muscular septum	1.8 initially, 2.95 at time of closure	None	Bilateral pulmonary contusions, left hemothorax, pneumomediastinum, and complex fractures of bilateral femurs	None	At time of trauma	3 months	19 mm on LV side, 7 mm on RV side	***	AV loop via RFA and RFV	Continuous TEE	10 mm Amplatzer ASDO	10 mm Amplatzer ASDO	Mild residual shunt with Qp/Qs 1.53 with self limiting hemolysis
Tang et al	2016	Blunt chest trauma from assault	Apical muscular septum	2.4	None	***	***	At time of trauma	During initial hospitalization	15.2 mm	***	AV loop via RIJ and unspecified arterial access	Continuous TEE	18 mm Amplatzer VSDO, 24 mm VSDO unavailable	24 mm Amplatzer ASDO	Mild residual shunt with Qp/Qs 1.3. Developed medically refractory hemolysis with high velocity shunt and bilaterally deformed discs requiring surgical removal and VSD closure with patch
Ling et al	2013	Blunt chest trauma (MVA)	Mid-muscular and basilar septum	1.6 (while on ECMO)	Disrupted tricuspid valve with flail leaflets	Fracture of pelvis, left femur, right tibia/fibula, right ankle, C7 transverse process, multiple rib fractures, open fracture of the right radius and ulna, and pulmonary contusions	Tricuspid valve replacement	At time of trauma	During initial hospitalization	***	***	AV loop via RFA and RFV	Continuous TEE	24 mm Amplatzer PI muscular VSDO	24mm Amplatzer PI muscular VSDO	Significant L to R shunt present thought secondary to tortuous defect and distortion of device necessitating coil embolization through L disc. RV disc partially in RA across disrupted TV requiring surgical repositioning and suture of RV disc.
Bauriedel et al	2001	Blunt chest trauma from fall	Mid-muscular to apical septum	1.8	Left ventricular laceration along apical wall causing tamponade and papillary muscle rupture of mitral valve	***	LV wall ligation and surgical MV replacement	8 weeks	8 weeks	12 mm during diastole, 4mm during systole (LV side) with two distinct buttonhole defects on RV side and two corresponding color jets on doppler	12 mm	AV loop via RFA and RFV	Continuous TEE	7 mm Amplatzer ASDO	7 mm Amplatzer ASDO	Slight residual shunt. Transient left bundle branch block, resolved after complete deployment.
Patient 1	2014	Penetrating stab	Anteroapical muscular septum	2	Apical laceration with tamponade	Left hemothorax	Apical laceration repair	At time of trauma	3 months	11 x 7mm	***	AV loop via RFA and RFV	Continuous TEE	14 mm Amplatzer VSDO (insecure positioning)	18 mm Amplatzer VSDO	Mild residual shunt
Patient 2	2016	Penetrating stab	Mid-muscular septum	1.7	***	***	***	At time of trauma	18 years	5 mm	***	AV loop via RFA and RFV	Continuous TEE	12 mm, 18 mm, 20 mm and 22 mm Amplatzer VSDO	18 mm Amplatzer ASDO	Trace residual shunt

*** denotes either information not available or not applicable.

4. Conclusions

The optimal timing of traumatic VSD closure should focus on hemodynamic and structural consequences of the defect, attributable symptoms, cardiac chamber size, and the degree of left to right shunting. VSD device selection depends on several key factors as listed above, and optimal sizing may prove to be difficult given the heterogeneity of traumatic defects. Nevertheless, transcatheter VSD closure can be a safe and effective alternative to surgical closure.

References

1. Sugiyama G, Lau C, Tak V, Lee DC, Burack J. Traumatic ventricular septal defect. *Ann Thorac Surg* 91 (2011): 908-910.
2. De'Ath HD, Vulliamy PE, Davies C, Uppal R. A large ventricular septal defect complicating resuscitation after blunt trauma. *J Emerg Trauma Shock* 5 (2012): 350-352.
3. Ivantury RR, Rohman M, Steichen FM, et al. Penetrating cardiac injuries: twenty-year experience. *Am Surg* 53 (1987): 310-317.
4. Kulshrestha P, Das B, Iyer KS, Sampath KA, Sharma ML, Rao IM, et al. Cardiac injuries-a clinical and autopsy profile. *J Trauma* 30 (1990): 203-207.
5. Brathwaite CEM, Rodriguez A, Turney SZ, Dunham CM, Cowley RA. Blunt traumatic cardiac rupture. *Ann Surg* 212 (1990): 701-704.
6. Asensio JA, Soto SN, Forno W, Roldan G, Petrone P, Pereira B, et al. Penetrating cardiac injuries: a complex challenge. *Injury* 32 (2001): 533-543.
7. Stein E, Daigle S, Weiss SJ, Desai ND, Augoustides JG. CASE 3–2011: Successful management of a complicated traumatic ventricular septal defect. *J Cardiothorac Vasc Anesth* 25 (2011): 547-552.
8. Harling L, Ashrafian H, Casula RP, Athanasiou T. Late surgical repair of a traumatic ventricular septal defect. *J Cardiothorac Surg* 9 (2014): 145.
9. Juneau D, Hermann D, Wells GL. Penetrating trauma resulting in ventricular septal defect. *World J Cardiovasc Surg* 4 (2014): 77-80.
10. Thandroyen FT, Matisonn RE. Penetrating thoracic trauma producing cardiac shunts. *J Thorac Cardiovasc Surg* 81 (1981): 569-573.
11. Ivantury RR, Rohman M, Steichen FM, Gunduz Y, Nallathambi M, Stahl WM. Penetrating cardiac injuries: twenty-year experience. *Am Surg* 53 (1987): 310-317.
12. Knott-Craig CJ, Dalton RP, Rossouw GJ, Barnard PM. Penetrating cardiac trauma: management strategies based on 129 surgical emergencies over 2 years. *Ann Thorac Surg* 53 (1992): 1006-1009.
13. Ali TA, Fatimi SH, Hasan BS. Transcatheter closure of a traumatic ventricular septal defect using an Amplatzer atrial septal occluder device. *Catheter Cardiovasc Interv* 82 (2013): 569-573.
14. Pedra CA, Pontes SC Jr, Pedra SR, Salerno L, Sousa JB, Miaira MA, et al. Percutaneous closure of postoperative and post-traumatic ventricular septal defects. *J Invasive Cardiol* 19 (2007): 491-495.
15. Cha EK, Mittal V, Allaben RD. Delayed sequel of penetrating cardiac injury. *Arch Surgery* 128 (1993): 836-841.
16. Suh WM, Kern MJ. Transcatheter closure of a traumatic VSD in an adult requiring an ASD occluder device. *Catheter Cardiovasc Interv* 74 (2009): 1120-1125.
17. Wilson W, Osten M, Benson L, Horlick E. Evolving trends in interventional cardiology: endovascular options for congenital disease in adults. *Can J Cardiol* 30 (2014): 75-86.

18. Bentham JR, Thomson JD. Current state of interventional cardiology in congenital heart disease. *Arch Dis Child* 100 (2015): 787-792.
19. Saurav A, Kaushik M, Mahesh Alla V, White MD, Satpathy R, Lanspa T, et al. Comparison of percutaneous device closure versus surgical closure of peri-membranous ventricular septal defects: a systematic review and meta-analysis. *Catheter Cardiovasc Interv* 86 (2015): 1048-1056.
20. Bauriedel G, Redel DA, Schmitz C, Welz A, Schild HH, Lüderitz B. Transcatheter closure of a posttraumatic ventricular septal defect with an Amplatzer occluder device. *Catheter Cardiovasc Interv* 53 (2001): 508-512.
21. Tang L, Tang JJ, Fang ZF, Hu XQ, Shen XQ, Zhou SH. Severe mechanical hemolysis after Transcatheter closure of a traumatic ventricular Septal defect using the Amplatzer atrial Septal Occluder. *Int Heart J* 57 (2016): 519-521.
22. Xi EP, Zhu J, Zhu SB, Yin GL, Liu Y, Dong YQ, et al. Percutaneous closure of a post-traumatic ventricular septal defect with a patent ductus arteriosus occlude. *Clinics* 67 (2012): 1281-1283.
23. Alidoosti M, Hoseini SK, Shafiee A. Managing a traumatic ventricular septal defect with atrial septal defect occluder device. *Cardiol in the Young* 23 (2013): 436-439.
24. Dehghani P, Ibrahim R, Collins N, Latter D, Cheema AN, Chisholm RJ. Post-traumatic ventricular septal defects—review of the literature and a novel technique for percutaneous closure. *J Invasive Cardiol* 21 (2009): 483-487.



This article is an open access article distributed under the terms and conditions of the [Creative Commons Attribution \(CC-BY\) license 4.0](https://creativecommons.org/licenses/by/4.0/)